International Journal of Clinical and Diagnostic Pathology



ISSN (P): 2617-7226 ISSN (E): 2617-7234 www.patholjournal.com

2020; 3(3): 238-243 Received: 15-08-2020 Accepted: 18-09-2020

Dr. Sridevi V

Associate Professor,
Department of Pathology, Sri
Muthukumaran Medical
College, Hospital and Research
Institute affiliated to Tamil
Nadu, Dr. MGR Medical
University, Mangadu, Chennai,
Tamil Nadu, India

Dr. Lionel Rohit Mathew

Assistant Professor,
Department of Pathology, Sri
Muthukumaran Medical
College, Hospital and Research
Institute affiliated to Tamil
Nadu, Dr. MGR Medical
University, Mangadu, Chennai,
Tamil Nadu, India

Dr. Saraswathi M

Professor, Department of Pathology, Sri Muthukumaran Medical College, Hospital and Research Institute affiliated to Tamil Nadu, Dr. MGR Medical University, Mangadu, Chennai, Tamil Nadu, India

Dr. CS Vijayalakshmi

Professor and Head, Department of Pathology, Sri Muthukumaran Medical College, Hospital and Research Institute affiliated to Tamil Nadu, Dr. MGR Medical University, Mangadu, Chennai, Tamil Nadu, India

Corresponding Author: Dr. Sridevi V

Associate Professor,
Department of Pathology, Sri
Muthukumaran Medical
College, Hospital and Research
Institute affiliated to Tamil
Nadu, Dr. MGR Medical
University, Mangadu, Chennai,
Tamil Nadu, India

Identification of helicobacter pylori infection in gastric biopsies: Prevalence and associated histopathology

Dr. Sridevi V, Dr. Lionel Rohit Mathew, Dr. Saraswathi M and Dr. CS Vijayalakshmi

DOI: https://doi.org/10.33545/pathol.2020.v3.i3d.289

Abstract

Introduction: Helicobacter pylori (H. pylori) infection affects about 50% of the world population. It is considered as one of the most common chronic bacterial infection in human and a major concern today because of its relationships with gastrointestinal diseases.

Aim and Objectives: The study was conducted with the aim to determine the prevalence of H. pylori in gastric mucosal biopsies, to correlate the findings with age and sex, to identify the various types of histopathological changes associated with H. pylori positive gastric mucosal lesions.

Material and Methods: The retrospective study was conducted on 362 cases of gastric mucosal biopsy from January 2017 to December 2019. Histopathological examination of the gastric mucosal biopsies was done for presence of H. pylori and associated mucosal changes. The presence of H.pylori on haematoxylin and eosin was confirmed by giemsa stain.

Result: A total number of 362 gastric biopsies were analysed. H. pylori were positive in 148 cases of gastric biopsies, which were seen predominantly in males (58.11%). H.pylori was more prevalent in antral mucosal biopsies with 92.57% than other sites. The prevalence of H.pylori was high in third to fourth decades (38.51%). Morphological feature commonly associated with the organism was lymphoid follicle and the common gastritis was chronic active gastritis.

Conclusion: The study reveals that H. pylori infection was prevalent in 40.88 % of gastric mucosal biopsies. The presence of H. pylori was strongly associated with lymphoid follicles. Early identification and treatment for eradication of H.pylori is necessary to prevent gastric complications.

Keywords: Gastric mucosal biopsy, Giemsa stain, Histopathology, Helicobacter pylori, Lymphoid follicles

1. Introduction

Helicobacter pylori (H.pylori) is a spiral-shaped motile gram-negative and microaerophilic bacterium which colonizes the gastric epithelium [1]. The major cause of chronic gastritis is H. pylori infection [2]. It inhabits the stomach and affects almost 50% of the world's population [3, 4]. This organism was first discovered by Dr. BarryMarshall and Robin Warren in the gastric mucosa of patients with gastritis and ulcers in 1982 [5, 6]. The low socioeconomic status, overcrowded living conditions and smoking are some of the risk factors associated with H. pylori infection [7, 8]. The production of urease by the microorganism helps it to proliferate and survive in the gastric environment and ability to adhere to the gastric epithelium [9]. Helicobacter pylori plays an important role in the pathogenesis of gastrointestinal diseases such as peptic ulcer disease, gastric adenocarcinoma and gastric lymphoma [10, 11, 12]. Infection with H.pylori may increase the risk of gastric lymphoma and 60% of cases evolve from chronic gastritis associated with H.pylori infection [2]. Its long-term colonization can provoke chronic inflammation and mucosal atrophy which can further lead to malignant transformation [13]. About 80% of population is infected with this bacterium in India and most of them are infected as early as 10 years of age [14, 15]. In India peptic ulcer disease especially duodenal ulcer disease is the most common manifestation of H. pylori infection [16]. Various diagnostic methods are available for the identification of H.pylori in gastric biopsies which aim for accurate detection of this organism. This includes non-invasive and invasive techniques [16]. Noninvasive methods include urea breath test (UBT), Stool antigen test and serology. Invasive techniques include Rapid Urease Test, histopathology, culture and Polymerase Chain Reaction (PCR) which

Require upper gastrointestinal endoscopy to obtain gastric biopsy samples [17]. Its presence can be easily diagnosed by rapid urease test at the time of upper gastrointestinal endoscopy. Rapid urease test is highly specific only when the bacteria density is high otherwise it produces false negative results [7]. But the histological examination is the gold standard for the diagnosis of H.pylori. [18,19] Culture can be done but it is a laborious and time consuming method. Histopathology is highly sensitive and specific especially in combination with special stains and immunohistochemistry [17]. The accurate detection of H. pylori is essential for managing infected patients and for eradicating the bacteria. This study was undertaken to find out the prevalence and histopathological features associated helicobacter pylori infection in gastric biopsies.

1.1 Aim and Objectives

- 1. To analyse the prevalence of H. pylori with the help of gastric endoscopic biopsies.
- 2. To correlate the values with age and sex of various H.pylori positive gastric mucosal biopsies
- To identify the different histopathological features in gastric mucosa associated with H. Pylori positivity for better identification and treatment.

2. Material and Method

This retrospective study was conducted Sri at Muthukumaran Medical college Hospital and Research institute over a period of three years from January 2017-December 2019 and 362 gastric biopsies were received during this period. Data analysis was done from all individuals referred to outpatient as well as inpatient department who had undergone gastric biopsy with the help of upper GI endoscopy for various dyspeptic symptoms. These patients did not respond to proton pump inhibitor. The gastric mucosal biopsy specimens were usually taken from the cardia, fundus, body and antrum areas showing abnormal mucosal changes with the help of endoscopy and sent for histological examination. The biopsy specimens were fixed in 10% buffered formalin then processed and embedded in paraffin. The paraffin sections were cut at 4 micron thickness and stained with Hematoxylin and Eosin (H &E). The upper gastrointestinal endoscopic findings were recorded and were correlated with histopathological findings. These biopsies were examined for presence of H .pylori using H&E and its associated features. The special stain modified Giemsa stain was used to confirm H. pylori infection. The tissues were also studied for associated features like gastritis, atrophy, lymphoid follicles, intestinal metaplasia and reported depending on it. The results and observation were analysed.

2.1 Inclusion Criteria

- 1. All non-neoplastic gastric endoscopic biopsies received in our department were included in the study.
- Gastric biopsies showing H.pylori positivity were included.

2.2 Exclusion Criteria

- 1. Biopsies received with incomplete history.
- All lesions of the oral cavity, pharynx oesophagus and duodenum.
- 3. All neoplastic gastric mucosal lesions.

3. Result

Total number of gastric endoscopic biopsies sampled from January 2017 to December 2019 was 378. For data analysis 362 cases met the inclusion criteria. Most of the biopsy samples were from antrum of the stomach. Out of the various types of gastric mucosal biopsies samples, antral mucosal biopsy was more prevalent about 58% (208 cases), the next common site of endoscopy biopsy was body mucosa with 102 numbers of cases, 30 cases from fundus and least was from cardia with 22 cases. (Fig: 1)There was male predominance with 209 numbers of males and rest females. (Fig: 2) The age range of the total samples varied from 15 to 74 years. Of the total samples, 148 biopsies showed H. pylori positivity (40.88%) and 214 biopsies were negative for H. pylori. (Table: 1) It was more prevalent between 31 and 40 years. Age range distribution of H. pylori positive cases 21 to 30 age group showed 14.86%, 31 to 40 showed 38.51% of cases, 41 to 50 had 29.05% of cases, 11.49 % in 51 to 60. Least number of cases was seen in age group of 71 to 80 with 0.68% cases. (Fig: 3) H. pylori positivity was present in 86 (58.11%) males and 62 (41.89 %) females of the total cases. (Table: 2) 141 cases of H. pylori positivity was identified by Haematoxylin and eosin stain which was confirmed by Giemsa and 7 cases was identified with the help of special stain Giemsa stain. (Fig: 4) Among the various gastric site of H pylori positive mucosal biopsies, antrum showed maximum number of H. pylori infection with 92.57 % followed by 6.08% of fundus biopsies and least was from body with 1.35%. H.pylori was not identified in cardia biopsies in our study. (Table: 3)

The gastric mucosal lesions were histopathologically characterized on the presence of glandular atrophy, intestinal metaplasia, foveolar hyperplasia, lymphoid follicles, ulcerations of gastric mucosa and reactive atypia. The presence of lymphoid follicles was observed in 41.22% of the biopsies, (Fig: 5) the rest mucosal biopsies showed changes with foveolar hyperplasia in 40 numbers of the cases. Glandular atrophy was observed in 19.59% of cases. Intestinal metaplasia was mostly focal in type which was seen in 10 cases. Ulcerated lesions and reactive atypia were diagnosed in 2.70 % of cases. (Table: 4) Inflammatory activity was most commonly seen in antrum when compared to other sites of biopsy. Chronic active gastritis (52.70 %) is the common inflammatory pattern associated with H. pylori infection followed by chronic persistent gastritis with 31.76 % of cases. Least form of gastritis was chronic follicular gastritis. (Table: 5)

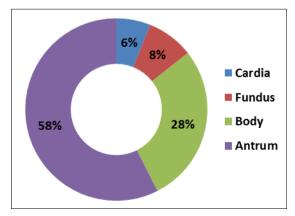

Fig 1: Prevalence of Gastric Mucosa biopsy site

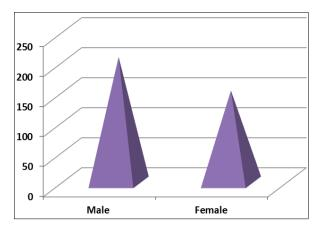

Fig 2: Sex distribution of total gastric biopsies

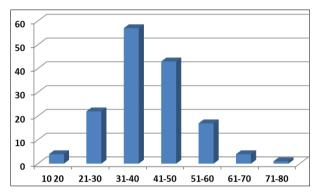

Fig 3: Age group of patients with positive H. pylori infection

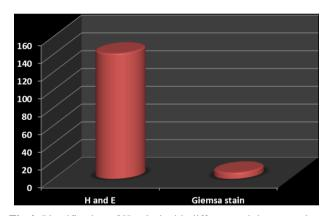

Fig 4: Identification of H pylori with different staining procedure

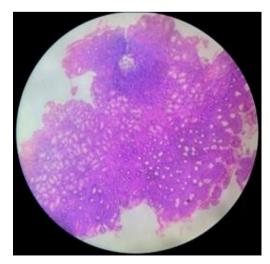

Fig 5: H&E, 10X: Gastric mucosa with lymphoid aggregate and chronic inflammatory infiltrate in lamina propria.

Table 1: Histopathologically positive H. pylori cases

Histopathological findings	Total no of biopsies	%
H.pyori positive cases	148	40.88
Negative cases	214	59.12
Total no of cases	362	100

Table 2: Sex distribution of H.pylori positive biopsies

Gender of the patient	No of patients	Percentage
Male	86	58.11%
Female	62	41.89%
Total no of H. pylori cases	148	100

Table 3: Prevalence of H. pylori positivity in Gastric Mucosa site

S.no	Site	No of cases	Percentage
1.	Cardia	0	0
2.	Fundus	9	6.08
3.	Body	2	1.35
4.	Antrum	137	92.57
	Total	148	100

Table 4: Histopathologic findings of the gastric mucosa in patients with H. pylori infection

S.no	Histological features	No of cases present	%
1.	Lymphoid follicles	61	41.22
2.	Foveolar hyperplasia	40	27.03
3.	Gandular Atrophy	29	19.59
4.	Intestinal metaplasia	10	6.76
5.	Ulcerated lesion	4	2.70
6.	Reactive atypia	4	2.70
	Total	148	100

Table 5: Histological inflammatory pattern in H.pylori positive mucosal lesions

Inflammatory pattern		%
Chronic active gastritis	78	52.70
Chronic persistent gastritis	47	31.76
Chronic follicular gastritis	23	15.54
Total	148	100

4. Discussion

Helicobacter pylori infection is a major cause of many gastro-intestinal diseases [20] Endoscopic examination followed by histopathology is now a day's standard care for most patients with upper gastrointestinal symptoms. Helicobacter Pylori is one of the commonest bacterial infection in humans, affecting half of the world's adult population [21]. It is the most common cause of chronic gastritis and has carcinogenic effect. It is high in developing countries and lower in the developed world. In this retrospective study, out of the total gastric biopsies received 362 cases of gastric mucosal biopsies were analysed. There was male predominance with 57.73% and female had 42.27 % similar to study done by Kadam P.N et al. and Parvez Mujawar et al. which also showed male patients outnumbered females [22, 23]. Among the various gastric biopsies antrum was the common site for biopsy with 58 %. Similar findings were found in studies done by Abilash SC et al., Krishnappa Rashmi et al. and Rupendra Thapa et al. [24, 25, 26]. The prevalence of H. pylori infection in gastric biopsies was 40.88% (148 cases). Parvez Mujawar et al. study showed 46.5% of positivity in their study [23]. Comparing the age distribution among the H. pylori

positive biopsies, third to fourth decade had more number of cases with 38.51% this finding correlated with the study done by Uppin MI et al., Parvez Mujawar et al. and Yakub MY et al. [7, 23, 27]. Fourth to fifth decade of age was the second highest number of cases received. Of the H. pylori positive cases male patients were 58.11% outnumbered the female cases. Parvez Mujawar et al. study also showed male predominance with 51.6% when compared to females [23]. Similarly Uppin MI et al., Shiva Raj et al., Raju Prasad et al. and Shrestha. R et al. study had more male cases than females [7, 11, 21, 28]. In our study H.pylori infection was seen commonly in antrum biopsies in about 92.57 % and second highest site of positivity was fundus. M Bhooma Reddy et al. study showed 85 % of H. pylori positivity in antral biopsies, next highest was fundus similar to our study [29]. Even in Trindade et al. study antrum was the commonest site for H pylori positivity Identification of H pylori was confirmed histopathological examination using H and E staining and giemsa staining. (Fig: 6) Haematoxylin and eosin staining showed 95.27 % positivity which was confirmed by giemsa staining.7 cases were identified only with the help of giemsa stain. Similar findings were also made by Uppin MI et al. [7]. For the identification of H.pylori, H and E staining was more adequate but giemsa staining had advantage of identifying more organisms easily and number of cases identified was more. It is simple, easy and consistent staining method. Giemsa is superior to H and E in identifying H.pylori organism. Marcela S. Boldt showed findings similar to our study [30].

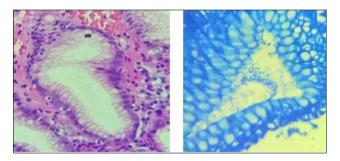

Fig 6: A- H&E, 40X, B – Giemsa stain 100 X: Gastric mucosal gland showing H pylori.

The data collected showed that the lymphoid follicles and collection of lymphocytes were present in 41.22 % of the H. pylori positive gastric biopsy samples. But 62 % of cases were present in Trindade et al; study [9]. Generally presence of lymphoid follicles is unusual in a normal or uninfected gastric mucosa. It appears within a week after the onset of acute infection by H. pylori [31] So there is association between presence of lymphoid follicles and H. pylori infection in our study similar to Trindade et al. and Lee I. et al. study [9,32]. The presence of foveolar hyperplasia in the gastric mucosal biopsy was 27.03 % in our study commonly seen in antrum region. There is a link between foveolar hyperplasia and H. pylori in the presence of chronic inflammation in studies done by Trindade et al. [9] which was similar to our study. So presence of both lymphoid follicles and foveolar hyperplasia changes in the gastric samples has shown a significant association with H. pylori. Glandular atrophy was seen in 19.59 % cases in the present study but studies done by Poonam.S et al. and Garg B et al.

showed only 12.36% and 12.33 % cases respectively which is less than our study [33, 34]. Intestinal metaplasia was present in 6.76% of gastric biopsies. Studies done by Poonam. S et al. and Atisook K et al. showed 7.87% cases and 8.2 % cases respectively [33, 35]. In the present study, ulcerative lesions and reactive atypia was found in 2.70 % of the H. pylori positive samples evaluated. Trindade et al. study showed higher prevalance of ulcerated lesions with 4.2% in their study [9]. Most of the biopsy samples from antrum and body showed chronic gastritis changes induced by H. pylori in concordance with Zhang RG et al. and Kusters JG *et al.* study [36, 37]. The gastric mucosal biopsy study showed chronic active gastritis with 52.70 % which was the most common histopathology findings. In KC Shiva Raj et al. and Shrestha. R et al study chronic active gastritis was common with 42.1%, 41.7% which is less prevalent than our study [11, 28]. Chronic persistent gastritis with 31.76 % was next common finding similar to KC Shiva Raj et al. and Shrestha. R et al. with 38.2% in their study [11, 28]. 15.54 % of chronic follicular gastritis cases were present in our study and Shrestha. R et al. study had 18.4% higher than our study [28]. Patients with chronic active gastritis had higher frequency of Helicobacter Pylori positivity in our study.

5. Conclusion

In our study, the prevalence of H. pylori was detected among the patients with gastrointestinal symptoms was 40.88%. H. pylori infection was higher in third to fourth age group patients. Male preponderance was seen in our study. The H. pylori colonization was seen more in antral mucosa than other sites. Histopathological finding commonly associated with H. pylori positivity was lymphoid aggregates and chronic active gatritis. All gastric mucosal biopsies should be routinely checked for presence of H. pylori and associated changes as they are prone to develop gastric cancer. Early and definitive diagnosis of H. pylori organism by histopathology is necessary which helps to initiate proper antibacterial therapy for the eradication of the bacilli. It also helps to control it and also for better patient recovery. The percentage of H. pylori infection present in our institution reflects that it is one of the major public health problems which have to be analysed for the benefit of patient's wellbeing.

6. References

- Godkhindi VM, Meshram DP, Deshpande SA, Kadam PN, Chavan YH. The histopathological study of various gastro-duodenal lesions and their association with Helicobacter pylori infection. IOSR Journal of Dental and Medical Sciences 2013;4(3):51-55.
- Hassan TM, Al-Najjar SI, Al-Zahrani IH, Alanazi FI, Alotibi MG. Helicobacter pylori chronic gastritis updated Sydney grading in relation to endoscopic findings and H. pylori IgG antibody: diagnostic methods. Journal of Microscopy and Ultrastructure 2016;4(4):167-174.
- 3. Eshraghian. "Epidemiology of Helicobacter pylori infection among the healthy population in iran and countries of the eastern mediterranean region: a systematic reviewof prevalence and risk factors." World Journal of Gastroenterology 2014;20(46):17618-17625.
- 4. Plummer M, Franceschi S, Vignat J, Forman D, C.de Martel, "Global burden of gastric cancer attributable to

- Helicobacter pylori". International Journal of Cancer 2015;136 (2):487-490.
- 5. Wang AY, Peura DA. The prevalence and incidence of Helicobacter pylori-associated peptic ulcer disease and upper gastrointestinal bleeding throughout the world. Gastrointest Endosc Clin N Am 2011;21:613-35.
- Chandramohan A, Ramadevi AV, Shenoy KT, Vasudevan S. Association of Helicobacter pylori infection with gastroesophageal reflux disease. Arch Med Health Sci 2016;4:22-5.
- 7. Mrutyunjay I. Uppin Kapildev K. Hannurkar. Prevalence of Helicobacter pylori in patients with peptic ulcer disease. Int. Surg. J 2018;5(4):1315-1318.
- 8. Calvet X, Ramirez Lazaro MJ, Lehours P, Megraud F. Diagnosis and epidemiology of Helicobacter pylori infection, Helicobacter 2013;18(1):5-11.
- Leda Maria Delmondes Freitas Trindade, Lania Barreto de Oliveira Menezesa, Adozina Marques de Souza Netaa, Paulo Candido Leite Rolemberga, Lais Dantas Souzaa, Ikaro Daniel de Carvalho Barretob, Luise Meurer. Prevalence of Helicobacter pylori Infection in Samples of Gastric Biopsies. Gastroenterol Res 2017;10(1):33-41.
- Sokwala A, Shah MV, Devoni S, Youga G. Helicobacter pylori: a ran-domized comparative trial of 7-day versus 14-day triple therapy. S Afr Med J 2012;102:368-71.
- 11. KC Shiva Raj, Lakhey A, Koirala K, Amatya GL.Prevalence of Helicobacter pylori among patients with dyspepsia and correlation between endoscopic and histological diagnosis. Journal of Pathology of Nepal. 2016;6:942-946.
- 12. Sayehmiri F, Kiani F, Sayehmiri K *et al.*, "Prevalence of caga and vaca among helicobacter pylori-infected patients in iran: a systematic reviewandmeta-analysis." The Journal of Infection in Developing Countries 2015;9(7):686-696.
- 13. Lee YC, Chen TH, Chiu HM, Shun CT, Chiang H, Liu TY. The benefit of mass eradication of Helicobacter pylori infection: a community-based study of gastric cancer prevention. Gut 2013;62:676-82.
- 14. Poddar U, Yachha SK. Helicobacter pylori in children: an Indian perspective. Indian Pediatr 2007;44:761-70.
- 15. Selvi Thirumurthi, David Y. Graham. Helicobacter pylori infection in India from a western perspective. Indian J Med Res 2012;136(4):549-562.
- Dr Ruby Elizabeth Elias, Dr Bindiya Gisuthan, Dr Deepthi Raj M.L. Role of Special Stain Giemsa in Demonstration of Helicobacter Pylori in Gastric Biopsies. JMSCR 2017;05(08):26482-26487.
- 17. Ju Yup Lee, Nayoung Kim. Diagnosis of Helicobacter pylori by invasive test: histology. Annals of Translational Medicine 2015;3(1):1-10.
- 18. Gupta E, Bhalla P, Khurana N. Histopathology for the diagnosis of infectious diseases. Indian J Med Microbiol 2009;27:100-106.
- Himani B. Pandya, Patel JS, Agravat HH, Patel SB, Minal Thakkar C. Identification of Helicobacter pylori by different conventional staining techniques and its comparison with polymerase chain reaction. Saudi Med J 2013;34(9):942-948.
- 20. Munish Rastogi, Dolly Rastogi, Shraddha Singh, Asha Agarwal, B.P. Priyadarshi, Tanu Middha. Prevalence of

- Helicobacter pylori in asymptomatic adult patients in a tertiary care hospital: A cross sectional study. Biomedical Research 2014;25(4):117-122.
- 21. Shakya Raju Prasad, Regmi S, Adhikari S. Prevalence of Helicobacter pylori among patients undergoing gastrodudenoscopy in a hospital in Western Nepal.Journal of Lumbini Medical College 2017;5(2):69-73.
- 22. Kadam PN, Chavan R YH, Shinde Aparna, Hanmante R.D. "The histopathological study of gastroduodenal biopsies and Helicobacter Pylori Infection in acid Peptic Disease Patients". Journal of Evolution of Medical and Dental Sciences 2013;2(27):4883-4889.
- Parvez Mujawar, Dhiraj B. Nikumbh, Kishor H.Suryawanshi, PoonamS. Pagare, Akshay Surana. Helicobacter pylori Associated Gastritis in Northern Maharashtra, India: A Histopathological Study of Gastric Mucosal Biopsies. Journal of Clinical and Diagnostic Research 2015;9(6):4-6.
- 24. Abilash SC, Hasaf Kolakkadan, Gitanjali MM, Shreelakshmidevi S, Balamuruganvelu S. Histopathologic Spectrum of Upper Gastrointestinal Tract Mucosal Biopsies: A Retrospective Study. Sch. J. App. Med. Sci 2016;4(5E):1807-1813.
- 25. Krishnappa R, Horakerappa MS, Ali K, Gouri M. A study on histopathological spectrum of upper gastrointestinal tract endoscopic biopsies. Int J Med Res Health Sci 2013;2(3):418-24.
- 26. Rupendra Thapa, Mamta Lakhey, Pradeep Kumar Yadav, Prakash Kandel, Choodamani Aryal, Kamana Subba. Histopathological Study of Endoscopic Biopsies. J Nepal Med Assoc 2013;52(190):354-6.
- 27. Yakoob MY, Hussainy AS. Chronic gastritis and Helicobacter pylori: A histopathological study of gastric mucosal biopsies. Journal of the college of Physicians and Surgeons Pakistan 2010;20(11):773-75.
- 28. Shrestha R, Koirala K, Shiv Raj KC, Batajoo KH. Helicobacter pylori infection among patients with upper gastrointestinal symptoms: prevalence and relation to endoscopy diagnosis and histopathology. J Fam Med Primary Care 2014;3(2):154-8.
- 29. M Bhooma Reddy, Awais Ghori, Rajendra Prasad Kathula. A study of changes in stomach wall at sites other than the ulcer in chronic duodenal ulcer patients. IAIM 2017;4(12):94-98.
- 30. Marcela S, Boldt, Rivelle Pereira D, Alfredo J. A. Barbosa. Histological identification of H. pylori stained by hematoxylin-eosin and Giemsa:review for quality control. J Bras Patol Med Lab 2015;51(2):108-112.
- 31. Hellstrom PM. Spotlight on gastroenterology the Nobel Prize Laureates in Physiology or Medicine 2005: John Robin Warren and Barry James Marshall. Scand J Gastroenterol 2005;40(12):1383-1385.
- 32. Lee I. Critical pathogenic steps to high risk Helicobacter pylori gastritis and gastric carcinogenesis. World J Gastroenterol 2014;20(21):6412-6419.
- 33. Poonam Sharma, Kuldeep Kumar Kaul, Manik Mahajan, Vijyant Singh Chandail, Kuldeep Goswami, Puneet Gupta, Histopathological Changes in Gastric Mucosal Biopsies in Chronic Gastritis and Correlation of Pathological Features with Helicobacter Pylori Infection. Trop J Path Micro 2015;1(1):8-15.
- 34. Garg B, Sandhu V, Sood N, Sood A, Malhotra V.

- Histopathological analysis of chronic gastritis and correlation of pathological features with each other and with endoscopic findings. Pol J Pathol 2012;63(3):172-8.
- 35. Atisook K, Kachinthorn U, Luengrojanakul P, Tanwandee T, Pakdirat P, Puapairoj A. Histology of gastritis and Helicobacter pylori infection in Thailand: a nationwide study of 3776 cases. Helicobacter 2003;8(2):132-141.
- 36. Zhang RG, Duan GC, Fan QT, Chen SY. Role of Helicobacter pylori infection in pathogenesis of gastric carcinoma. World J Gastrointest Pathophysiol 2016;7(1):97-107.
- 37. Kusters JG, van Vliet AH, Kuipers EJ. Pathogenesis of Helicobacter pylori infection. Clin Microbiol Rev 2006;19(3):449-490